THE HEATZT'S ANATOMY

BRACHIOCEPHALIC ARTERY

SUPERIOR VENA CAVA

RIGHT PULMONARY ARTERY

RIGHT PULMONARY VEINS

RIGHT ATRIUM

ATRIOVENTRICULAR (TRICUSPID) VALVE

INFERIOR VENA CAVA

RIGHT VENTRICLE



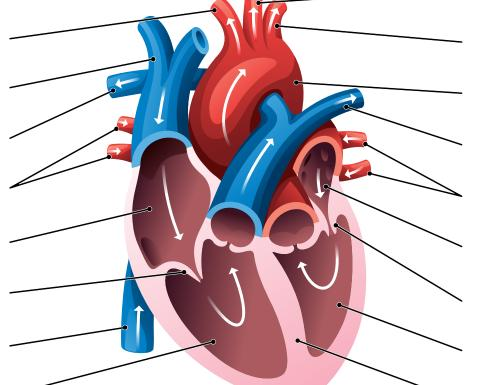

LEFT COMMON CAROTID ARTERY

LEFT SUBCLAVIAN ARTERY

AORTA

LEFT PULMONARY ARTERY

LEFT PULMONARY VEINS

LEFT ATRIUM

ATRIOVENTRICULAR (MITRAL) VALVE

LEFT VENTRICLE

SEPTUM





To learn more about your heart health, or to learn about specific conditions or procedures, go to

www.SecondsCount.org